Technetium labeled autologous polyclonal immunoglobulin G (IgG) for scintigraphy of inflammation

Nataša V Budihna, Silvester Kladnik, Tomaž Benulič¹, Metka Milčinski

Nuclear Medicine, University Medical Center, 'Institute of Oncology, Ljubljana, Slovenia

Background: Radiolabeled heterologous polyclonal human gamma globulins (HIG) have been used for detection of inflammation. Autologous immunoglobulins have been successfully used for detection of inflammation in animals.

Aim of our study was to assess feasibility of directly labeled autologous lgG, separated from patients' sera, for imaging of infection.

Methods: autologous IgG were separated from patients' sera using fast protein liquid chromatography (FPLC) and directly radiolabeled with ""Tc. Planar scintigraphy was performed in 18 patients with suspected inflammation.

Results: sensitivity of autologous IgG scintigraphy was 66 % and specificity 80% when compared with other investigations and final diagnosis.

Conclusion: The method seems promising for detection of inflammation although studies comparing radiolabeled autologous IgG compared to heterologous are necessary to prove superiority of either method.

Key words: autologous lgG, Tc-labeled scintigraphy of inflammation – radionuclide imaging; lgG – diagnostic use; technetium – diagnostic use

Introduction

Radiolabeled heterologous polyclonal human gamma globulins (HIG) have been used several years for detection of inflammation¹⁻⁴ and accuracy to detect infection is excellent in selected patients.³ Uptake of IgG in some tumors was shown as well.² HIG are easy to prepare and thus useful for routine clinical work although radiolabeled leukocytes are superior in the diagnosis of focal purulent disease.⁶ Distribution of various HIG preparations in vivo does not always follow identical pattern, as shown in baboon experiments. Louw et al. believe that it

Correspondence to: Prof. Nataša V. Budihna, M.D., Ph.D., Department of nuclear medicine, University medical center, Zaloška 7, 1000 Ljubljana. Slovenia. Phone: +386 61 316 855. Fax: +386 61 132 72 72. The work was in part supported by research grant no. J3-6208-312-94, Ministry of Science and Technology, Slovenia.

UDC: 616-002.182-07-097

depends on degree of damage of commercially available IgG caused during the preparation.⁷

Dormehl and coworkers⁸ showed foci of inflammation with autologous labeled IgG in baboon experiments. They consider autologous IgG most closely related to intact IgG. Labeled autologous IgG are even less likely to cause allergic reaction in recipient than the heterologous ones and could therefore be useful for repeated investigations in humans.

Aim of our study was to evaluate the feasibility and possible contribution of autologous IgG, separated with fast protein liquid chromatography (FPLC) and directly labeled with ^{99m}Tc, for scintigraphy in patients with inflammation.

Patients and methods

Separation of Ig G

Five to 10 ml of patient's blood were withdrawn and serum was separated. Serum was exposed to

0.3 % sodium cholate (Merck) for 24 hours before further manipulation to prevent contamination of the chromatographic system.⁹

For separation of lg from the serum, 3.0 ml of serum were precipitated with 3.0 ml of cold saturated ammonium sulfate solution. The resulting suspension was incubated and mixed during next 30 minutes. Centrifugation at 2000 g and 4° C for 15 minutes followed. The supernatant was discarded and the precipitate redissolved in 1.0 ml of 0.15 Mol/L and pH 6.5 phosphate buffer. The resulting solution was precipitated with 1.0 ml of saturated ammonium sulfate and centrifuged under the same conditions again. The precipitate was redissolved in 1.0 ml of phosphate buffer and passed through a 0.22 µm Millipore filter.

Second step of the separation procedure was *lgG* separation. The method was originally used for *lgM* isolation from human serum.¹⁰ Our modification is described in detail elsewhere.¹¹ In short, slower flow rate than the originally proposed resulted in improved separation of *lgG* from *lgA*. For this purpose, FPLC using strong anion exchange column Mono Q HR 5/5 (Pharmacia), HPLC Gradient Pump 2249 (LKB), ultraviolet light (UV) detector Uvicord SD 2510 (LKB), Rheodyne injector, fraction collector RediFrac (Pharmacia) and recorder REC-481 (Pharmacia) were used.

Sample of 200 ml autologous Ig solution was used with FPLC. Following solutions were used: 0.15 Mol/l phosphate buffer pH 6.5 (buffer A) and 0.30 Mol/l phosphate buffer pH 6.5 (buffer B). Mono Q HR 5/5 was rinsed with 20 % ethanol and equilibrated with buffer A before use. First elution was performed with buffer A for 10 minutes, the second elution with buffer B for 15 minutes at flow rate of 0.5 ml/min.

Different immunoglobulin classes were detected with measurement of UV absorption and separately eluted. IgG were detected at UV wavelength 277 nm and at absorbancy range 1.0 AUFS (absorbance units full scale, as defined by manufacturer). IgG were eluted at the first, IgA at the second and Ig M at the third UV absorption peak.

Confirmation of lgG was accomplished with immunoelectrophoresis. The first fraction of the eluate, containing lgG, was collected separately and its total volume of approximately 0.4 ml was used for direct radiolabeling.

Direct labeling of IgG with ^{99m}Tc

The labeling was accomplished using the method of Pettit¹² with stannous tartrate as reducing agent for

pertechnetate. IgG solution was preincubated for 20 minutes at room temperature with 50 ml of 2.1 x 10⁻³ Mol/L stannous tartrate solution (Sigma) and 500-800 MBq ^{99m}TcO₄ were added in a volume as small as possible. Incubation at 40° C for 10 minutes followed. 100 μ l of saturated NaHCO₃ were added thereafter and incubated again at 40° C for 20 minutes. The solution was passed through a 0.22 μ m Millipore filter.

Quality control

The quality control of radiolabeled $\lg G$ was performed in two systems of ascending instant thinlayer chromatography (ITLC) using silica gel strips (Gelman) of 1 × 12 cm size. Methanol (85 %) was used as solvent in the first ITLC system. Free pertechnetate moved within the solvent front, while the radiolabeled $\lg G$ and colloidal forms of technetium remained at the start.

Silica gel strips were soaked with serum albumin (5 g/L), rinsed in deionized water and allowed to dry. They were used in the second ITLC system as a supporting phase while the mixture of solvents (C_2H_3OH : NH_4OH : H_2O in 2:1:5 ratio) served as a mobile phase. The colloidal forms of technetium (hydrolyzed or reduced technetium) remained at the start, while the labeled IgG and free pertechnetate moved with the solvent's front.

The percentage of free pertechnetate was calculated from the radioactivity of the solvent's front in the first ITLC system. The radioactivity at the start of the second ITLC system represented the colloidal forms of technetium.

The difference between distribution of radioactivity in the first and in the second ITLC system gave the estimation of radioactivity bound to IgG.¹³

Radiolabeled IgG was incubated in autologous serum at 37° C for 18 hours to test in vitro stability of radiolabeled autologous IgG.

Patients

The study protocol was approved by the national ethical committee. All patients gave informed consent before entering the study.

Eighteen nonselected patients with proven or suspected infection were included. Blood sample was withdrawn one day before the scintigraphic investigation.

Autologous immunoglobulins were labeled with technetium-99m (500 - 800 MBq) on the following day and reinjected intravenously. Acquisition of scintigraphic data followed.

Scintigraphy

Planar spot view scintigrams of the whole body were acquired in anterior and posterior projections with a large field of view gamma camera (Siemens Basicam), equipped with LEAP collimator and connected to a computer (McIntosh IIfx, McLear software for nuclear imaging), at 30 minutes, 3-6 hours and 17 hours after intravenous injection of autologous radiolabeled IgG.

Data analysis

Scintigrams were analyzed by two experienced observers, blinded to the clinical data. The lesion to background uptake of ^{99m}Tc IgG was evaluated visually and the uptake intensities compared. Accumulation of labeled IgG in liver, kidneys, spleen and bone marrow as well as in the blood pool in the first phase after application was considered normal. The uptake in organs and tissues higher than the normal background was considered abnormal. Studies with nonconclusive accumulation in organs other than the normal distribution were reported as equivocal. Final decision was made by consensus in case of disagreement of separate readings of the two observers.

The results of scintigraphy with ⁹⁹ⁿTc IgG were compared with final diagnosis and with findings of all available investigations as bone scan, radiograms. computed tomography, ultrasound, erythrocyte sedimentation rate and white blood cell count.

Scintigraphy was validated using sensitivity and specificity of the new method compared with the final diagnosis for all studies. False positive or negative results were analyzed in detail.

Results

IgG separation and labeling

IgG were completely separated from other immunoglobulins in all sera as confirmed with chromatography. The labeling efficiency of isolated autologous IgG was above 95 %. Labeled ⁹⁹ⁿTc-IgG were stable in vitro. Only 2.5 % of free pertechnetate and 4.6 % of colloid was detected after 18 hours' incubation at 37 °C.

Patients

No adverse reaction was observed after intravenous application of autologous ^{99m}Tc-lgG to the patients.

Seven men and 11 women, in average 46 (±15.6) years old, all with suspected inflammatory lesions were included. Two patients had spondylodiscitis, single patients had discitis and paravertebral abscess, discitis and psoas abscess, paravertebral, suspected pancreatic, gluteofemoral and paranephric abscess. Osteomyelitis was suspected in four patients, pulmonary sarcoidosis in 2 and 4 patients were investigated for suspected myocarditis (Table 1). Average duration of inflammation in patients (except in patients with sarcoidosis and myocarditis) was 2.8 (± 3.1) months. Most patients were treated with antibiotics at the time of scintigraphy. Only 2 patients with suspected osteomyelitis, 2 with sarcoidosis and 3 with myocarditis did not have antibiotic therapy.

Eight suspected inflammatory lesions were true positive and 4 true negative. In one patient with suspected inflammation in recent bone fracture the lesion was false positive. False negative were 3 lesions in patients with psoas or paravertebral abscesses and in one patient with spondylodiscitis in previously irradiated area. Results of scintigraphy in two patients with dilatative cardiomyopathy after myocarditis and in one patient with sarcioclosis were equivocal.

Eight of 17 lessions in suspected inflammation were true positive, 4 were true negative, 4 were false positive and 1 false negative: calculated sensitivity of our method (without the three equivocal cases) in detection of inflammation is 66 % and specificity 80 %.

Discussion

Detection of inflammation with heterologous polyclonal human gamma globulins (HIG) is well accepted. As autologous IgG are considered to be most closely related to the intact IgG,⁸ they might also have more specific affinity for patient's antigens than the heterologous ones and could therefore be suitable for investigations in humans. Radiolabeled autologous IgG are not likely to cause allergic reaction in the recipient than heterologous polyclonal HIG.

Autologous technetium labeled lgG could be therefore useful for detection and follow-up of patients with inflammation or tumors without risk of immunologic reactions and with low radiation exposure.

Our study was planned to evaluate feasibility of autologous lgG, separated with fast protein liquid

Num	Number	202		Diagnosis	Duration	Computed Tomography			99m Tc-lgG Scintigram	Labeled Leucocyte	Scintigram	
	Female	쿴		Discitis L4/5	2 months	Discitis			Uptake	Uptake	ESR 22. 1 4/5	I encocytes 8 5
9	Female	35	Anti- biotics	Paravertebral abscess. disciti	l week	Paravertebral lesion. discitis 1 4/5			Uptake L4/5		Uptake L4/6	ESR 102. Leucocytes 9.1
ŝ	Female	58	Anti- biotics	Östeosynthesis	2 months	Fragments of bone without			Uptake in fracture	Negative	Uptake in fracture	ESR 45. Leucocytes 8.1
4	Female	65	Anti- biotice	Spondylo discitis	10 dave	L3/5 degenerative			Negative		Low uptake	EST 120
S	Female	59	Anti- biotics	Paranephritic	2 2 months	502 INID	Parane- nhric fluid	Pus	Paranephric untake			ESR 32
9	Female	36	Anti-	Post osteo-	5 monthe				Negative			
٢	Female	11	Anti- biotics	Discitis. psoas abscess	6 months	Inflammation left SIS, L4/5. psoas		Pus in psoas	Uptake L4/5	Negative	Uptake L4/5	ESR 60
×	Female	58	Anti- biotics	Osteomyeitis in femoral	3 months	Partially healed			Uptake femur		Uptake femur	Hemoculture Streptococcus
6	Male	64	Anti- biotics	Gluteofemoral abscess	1 month	Discitis L4/5. pus in thigh			Uptake L4/5.	Uptake gluteal	Uptake L4/5	Positive hemoculture
10	Male	56		Pancreatic cyst	2 monthe	Cyst in pancreas	Cyst in		Negative	Negative		
Ξ	Male	49	Anti- biotics	Paravertebral abscess	3 weeks	Spondylo- Iysis L.5	Heart. bdomen normal		Negative			Hemoculture Staphyloccocus
12	Male	45		Dilatative myocardiopathy post myocarditis	2 months	Enlarged heart	No pericardial effusion	Few signs of myocar-	Equivocal in myocardium	Antimyosin antibodies positive		
13	Female	20		Postpartal] month	Enlarged heart	Intracardial	sum	Uptake in the heart			
Ť	Male	25		Dilative myocardiopathy post myocarditis	18 months	Enlarged heart	No pericardial effusion	Few signs of myocar-	Equivocal in myocardium	Antimyosin antibodies equivocal		
15	Male	74		Pulmonary	120 monthe	Thorax radiogram		sum	Equivocal			ESR 4
16	Female	1		Pulmonary	24	Hilar lymph nodes			Equivocal			
11	Female	7 3	Anti- biotics	Sepsis. Suspected myocarditis	nonth				Negative			Leucocytes 13.8
18	Male	37		Oste oarthritis	12 months	Oste oarthritis			Negative		Oste oarthri tis	

Table 1. Patient's data.

chromatography (FPLC) and directly labeled with ⁹⁹Tc, for scintigraphy of inflammation. Modified flow rate with FPLC allowed complete separation of IgG from other serum proteins. In vivo instability of technetium labeled IgG was shown to be a problem with direct labeling via stannous ion reduction.14 Hnatowich and coworkers found evidence of in vivo transchelation of 99mTc to cistein as a cause of high renal radioactivity. They also observed IgG fragmentation after stannous ion reduction. Fragments can be excreted via kidneys as well. Our studies in vivo¹¹ demonstrated high radioactivity in kidneys and in urinary bladder but not in the thyroid, what is consistent with stable binding of technetium. Stability of directly labeled 99mrTc-IgG complex was in our study proved in vitro. Concentration of radioactivity in lesions was high enough to allow scintigraphic visualization of most inflammatory lesions in spite of shortcomings of direct labeling of autologous IgG with ^{99m}Tc.

The mechanism of IgG accumulation in inflammatory and neoplastic lesions is not entirely understood. One of the most important reasons for IgG uptake in inflammatory lesions is increased vascular permeability and the diffusion at the site of inflammation.¹⁵ Some authors suppose that the attraction between Fc region of IgG and Fc receptors on the leukocytes and bacteria allows accumulation of labeled substances.^{16–18} The type of immunoglobulin was shown to play a role in accumulation at the site of inflammation.¹⁹

The results of scintigraphy in our patients with infection were comparable to the results of studies with heterologous technetium labeled IgG.4-20 Autologous ^{99m}Tc-lgG are not equally successful in detection of all types of inflammation. Satisfactory results were achieved in patients with spondylodiscitis (Figure 1). The fact that labeled leucocytes have limitations for scintigraphy of inflammation in spinal region^{5, 12} warrants further study of this specific application of radiolabeled ^{99m}Tc-lgG. On the other hand, because of high blood pool activities the results in patients with myocarditis and sarcoidosis were equivocal. False negative autologous ^{99m}Tc-lgG scintigram in paravertebral or psoas abscesses was the rule in our study. It was probably due to high background of the spine, liver and kidneys in comparison with the uptake in the abscess. The false negative scan in spondylodiscitis in a patient with previously irradiated spine was probably due to low bone metabolism and lowered perfusion of that area. False positive uptake in a recent unhealed fracture and in some osteoarthritic joints showed the low specificity of the new method. The results of our study are encouraging in patients with spondylodiscitis. Larger group of patients should be studied for more reliable evaluation of sensitivity and specificity of scintigraphy with autologous ^{99nr}Tc-IgG. Furthermore, tomographic techniques would improve diagnostic accuracy of our method. Studies comparing technetium labeled autologous with heterologous IgG are necessary to prove possible differences between the two methods. Newer direct labeling techniques²² probably have advantages for scintigraphy with autologous and heterologous polyclonal IgG.

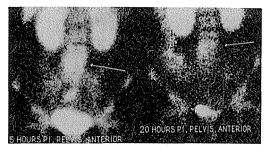

Figure 1. Scintigram with autologous IgG labeled with technetium-99m in a patient with discitis in the lumbar spine. High uptake of technetium-99m labeled autologous IgG is shown in 4th and 5th lumbar vertebrae.

Conclusions

The present study proves safe and feasible use of autologous lgG, directly labeled with technetium, for scintigraphy in patients. Convincing uptake of autologous ^{99m}Tc-IgG was shown in inflammatory lesions like spondylodiscitis. It is suitable for repeated use because there is no danger of allergic reaction in the recipient. The method of separation and labeling is to complicated to be used unselectively in routine clinical practice.

Reference

- Rubin RH, Fishman AJ, Needlman M et al. Radiolabeled, nonspecific, polyclonal human immunoglobulin in the detection of focal inflammation by scintigraphy: comparison with Gallium-67 citrate and technetium-99m-labeled albumin. J Nucl Med 1989; 30: 385-9.
- 2. Rubin RH, Fishman AJ, Callahan JR et al. ¹¹¹In-labeled, nonspecific, immunoglobulin scanning in the

detection of focal infection. N Engl J Med 1989; 321: 935-40.

- Buscombe JR, Lui D, Ensing G, de Jong R, Ell PJ.
 ^{99m}Tc-human immunoglobulin (HIG) first results of a new agent for localization of infection and inflammation. *Eur J Nucl Med* 1989; 16: 649-55.
- Corstens FHM, Oyen WJG, Becker WS. Radioimmunoconjugates in the detection of infection and inflammation. *Semin Nucl Med* 1993; 13: 148-64.
- Serafini AN, Garty I, Vargas-Cuba R et al. Clinical evaluation of a scintigraphic method for diagnosing inflammations/infections using indium-111-labeled nonspecific human Ig G. J Nucl Med 1991; 32: 2227-32.
- Hovi I. Taavitsainen M, Lantto T, Vorne M, Paul R, Remes K. Technetium-99m-HMPAO-labeled leukocytes and technetium-99m -labeled human polyclonal immunoglobulin G in diagnosis of focal purulent disease. J Nucl Med 1993; 34: 1428-34.
- Louw WKA, Dormehl IC, Hugo N, Redelinghuys IF. Species and immunoglobulin preparation related effects on the biodistribution of technetium labeled immunoglobulin G in a baboon model. *Eur J Nucl Med* 1993; 20: 96-100.
- Dormehl IC, Louw WKA, Hugo N. Biodistribution and accumulation in inflammatory lesions of different thiol reduction-mediated ^{99m}Tc-Ig G preparations in baboon models. *Nucl Med Commun* 1994; 15: 475-82.
- Horowitz B, Wiebe ME, Lippin A, Stryker MH. Inactivation of viruses in labile blood derivatives. *Transfusion* 1985; 25: 516-22.
- Sampson IA, Hodgen AN, Arthur IH. The Separation of immunoglobulin M from human serum by fast protein liquid chromatography. *J Immunol Methods* 1984; 8: 9-15.
- Kladnik S, Budihna NV, Batagelj I, Gubina M. Separation and technetium labeling of autologous polyclonal immunoglobulin G. *Nucl Med Biol* 1996 (in press).
- Pettit WA, DeLand FH, Bennett SJ, Goldenberg DM. Improved protein labeling by stannous tartrate reduction of pertechnetate. *J Nucl Med* 1980; 21: 59-62.

- Thrall JH, Freitas JE, Swanson D et al. Clinical comparision of cardiac blood pool visualisation with technetium-99m red cell labeled in vivo and with technetium-99m-human serum albumin. *J Nucl Med* 1978; 19: 796-803.
- Hnatowich DJ, Mardirossian G, Rusckowski M, Fogarasi M, Virzi F, Winnard PJr. Directly and indirectly technetium-99m-labeled antibodies - A comparison of in vitro and animal in vivo properties. *J Nucl Med* 1993; 34: 109-19.
- Oyen WJG, Claessens RAMJ, van der Meer JWM, Corstens FHM. Biodistribution and kinetics of radiolabeled proteins in rats with focal infection. *J Nucl Med* 1992; 33: 388-94.
- Fischman AJ, Rubin RH, White AA et al. Localization
 Fc and Fab fragments of nonspecific polyclonal Ig G at focal sites of inflammation. J Nucl Med 1990; 31: 1199-205.
- Demacker PNM, Dormans TPJ, Koenders EB, Corstens FHM. Evaluation of Indium-111-polyclonal immunoglobulin G to quantitate atherosclerosis in Watanabe heritable hyperlipidemic rabbits with scintigraphy: Effects of age and treatment with antioxidants or ethinylestradiol. *J Nucl Med* 1993; 34: 1316-21.
- Calame W, Feitsma HIJ, Ensing GJ et al. Detection of a local staphylococcal infection in mice with technetium-99m-labeled polyclonal human immunoglobulin J Nucl Med 1991; 32: 468-73.
- Fritzberg AR, Beaumier PL. Targeted proteins for diagnostic imaging: does chemistry make a difference? J Nucl Med 1992; 33: 394-7.
- Sciuk J, Brandau W, Vollet B et al. Comparison of technetium 99m polyclonal human immunoglobulin and technetium 99m monoclonal antibodies for imaging chronic osteomyelitis. *Eur J Nucl Med* 1991: 18: 401 - 7.
- Goldenberg DM, Larson SM. Radioimmunodetection and cancer identification. J Nucl Med 1992; 33: 803-14.
- Sykes T R, Woo T K, Baum R P, Qi P Noujaim A A. Direct labeling of monoclonal antibodies with photoactivation. J Nucl Med 1995; 36: 1913-22.